

IP International Journal of Maxillofacial Imaging

Volume - 4, Issue - 1, Year - 2018 (www.ijmi.in)

IP International Journal of Maxillofacial Imaging (IJMI) open access, peer-reviewed quarterly journal publishing since 2015 and is published under the Khyati Education and Research Foundation (KERF), is registered as a non-profit society (under the society registration act, 1860), Government of India with the vision of various accredited vocational courses in healthcare, education, paramedical, yoga, publication, teaching and research activity, with the aim of faster and better dissemination of knowledge, we will be publishing the more...

Call for paper

We cordially invite faculty, researchers, and scholars to submission of your valuable contribution to our Upcoming issues. It is a double-blind, peer-review, and Open Access (OA) journal and accepts manuscripts as research papers, review articles, case reports, short communication, etc.

Manuscript Submission Guidelines

To submit your manuscript, first-time users click the Register button from the submission portal. If you are already a registered user, log in as an author and post your manuscript for further peer-review process. Manuscripts submitted for consideration and inclusion in upcoming issues must follow https://www.ijmi.in/info/author and be submitted by 2025-02-06.

Submit Manuscript

Advertisement

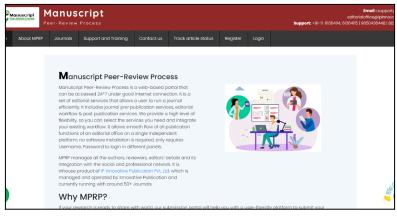

CONTENTS

Original Article:

Diagnosis of cervico facial lymphadenopathy by color doppler ultrasound 1-7

Gayathri. R, G. Maragathavalli, T.N. Umamaheswari, Prabhu. K

Applicability of Cameriere's method of age estimation in children on Nepalese population residing in central region of Nepal 8-11

Deepika Kapoor, Deepanshu Garg

Prevalence of odontogenic cysts in patients visiting a tertiary Dental Care Hospital in North India-An 8 year experience 12-17

Akhilanand Chaursia, Gaurav Katheriya

Estimation of the age of senegalese children based on panoramic radiography of the third mandibular molar 18-22

Mamadou Lamine Ndiaye, Sankoug Soumboundou, Mamadou Tidiane Diallo, Mohammed Taha Mokssite, Babacar

Evaluation of mental foramen â€" A CBCT assessment 23-26

Gareema Raju, V. Sairam, Geethamalika, Vikas, Suguna

Case Report:

Cone beam CT - A preferable imaging modality to diagnose stafne's bone cavity 27-29

Ajay Parihar, Ashish Saxena, Amit Rawat, Nimesh Jain

Frontal bone fracture- A case report 30-32

Vidya Holla. A, Ragavendra Kini, Prasanna. Rao, Devika. N. Shetty, Shree Laxmi Nair

Radiographic revelation of an unusual inflammatory odontogenic cysts of mandible 33-35

Vinuthna Marneni, Shakuntala Soujanya. V, Abhishek Reddy. N

Generalized hypercementosis â€" A report of an incidental finding 36-38

Purva B. Butala, Purv S. Patel

Advertisement

